

## Histopathological Assessment of Gallbladder Health and Gallstone Formation in Rabbits: The Interplay of Oxidative Stress, Lithogenic Diets, and Antioxidant Intervention

Rizgar Khalid Nabi , Tareek A. Abdal , Mahdi A. Abdullah & Balqees A. Ali  
College of Veterinary Medicine, University of Dohuk, Iraq

**Submitted:** May 21, 2025  
**Revised:** July 28, 2025  
**Accepted:** August 19, 2025

### Correspondence

Rizgar Khalid Nabi  
[rizgar.nabi@uod.ac](mailto:rizgar.nabi@uod.ac)

**Abstract** Gallstones are crystalline deposits that form in the gallbladder, often due to bile stasis, dietary factors, and oxidative stress, leading to significant gallbladder dysfunction. This study aimed to evaluate the pathological impact of oxidative stress, lithogenic diets, and antioxidant therapy on gallbladder health and gallstone formation in rabbits. The working hypothesis proposed that gallbladder dyskinesia, linked to pathological wall changes and bile stasis, plays a central role in gallstone formation. Thirty-six healthy local rabbits (10–14 months old, 900–1480 g) were allocated into six groups, each with three males and three females. The **control group** received a standard diet and water. The **H2O2 group** was given a standard diet plus 1% hydrogen peroxide in water to induce oxidative stress. The **DHC + H2O2 group** received 1% dihydrocholesterol (starting week 4) and 1% H2O2 to simulate cholesterol gallstone development. The **DHC + vitamin AD3E group** followed the same lithogenic diet and were injected with vitamin AD3E (0.1 ml/kg) twice weekly as antioxidant therapy. The **cholic + H2O2 group** was administered 0.5% cholic acid (from week 4) and 1% H2O2. The **cholic + vitamin AD3E group** had a similar cholic acid diet along with vitamin AD3E injections. At week six, all rabbits were euthanized, and gallbladders were collected for analysis. The results showed that combining a lithogenic diet with oxidative stress significantly induced gallstone formation and gallbladder damage. Antioxidant therapy with vitamin AD3E offered partial protection, reducing oxidative stress and inflammation. However, 50% of rabbits in the DHC + vitamin AD3E group still developed gallstones, compared to 100% in the DHC + H2O2 group. In conclusion, lithogenic diets combined with oxidative stress accelerate gallstone development and cause epithelial damage, while antioxidant therapy mitigates but does not entirely prevent these effects. Further studies are needed to explore the protective mechanisms of antioxidants.

**Keyword:** Gall bladder, lithogenic diets, Gallstone, Histopathological changes, Rabbit

©Authors, 2025, College of Veterinary Medicine, University of Al-Qadisiyah. This is an open access article under the CC BY 4.0 license (<http://creativecommons.org/licenses/by/4.0/>).

### Introduction

Gallstone diseases (GDs) affect approximately 10–20% of adults worldwide (2), placing a substantial financial burden on healthcare systems due to associated complications and health issues. The development of GDs is driven by a complex interplay of genetic and environmental factors (3), among which oxidative stress (OS) has emerged as a potential contributor. OS refers to an imbalance between the production of free radicals and the body's antioxidant defenses (4), leading to potential damage to cellular proteins, lipids, nucleic acids, and carbohydrates (5), which may play a role in the pathogenesis of GDs. Diets rich in fat and protein are strongly associated with oxidative stress, as they contribute to increased protein carbonylation and lipid per oxidation while weakening antioxidant defense

mechanisms (6; 7). Under normal conditions, the body's antioxidant systems and repair mechanisms are sufficient to identify and eliminate molecules damaged by free radical activity (8; 9; 10). Additionally, mild oxidative stress can typically be managed by most cells in the body (11). The balance between the production of free radicals and their elimination by specific antioxidants is crucial (12). Disruption of this balance, either through reduced antioxidant activity or excessive production of free radicals, can lead to an overproduction of reactive oxygen species (ROS), which may cause harm to cells. The precise cause of cholesterol gallstone disease (CGD) has long been a subject of scientific investigation. Initially, it was believed to result from an inflammatory condition of the gallbladder, characterized by cellular shedding and the formation of abnormal substances (13). However,

current understanding highlights that the liver's production of cholesterol-supersaturated bile is a central factor and a necessary prerequisite for the development of CGD (13). Gallstones primarily produced by imbalance among the main components of bile—cholesterol, phospholipids, and bile salts (14). Cholesterol precipitation and bile super saturation occur when there is excessive cholesterol, insufficient bile salts or phospholipids, or a combination of both. Maintaining cholesterol homeostasis is crucial to preventing gallstone formation, with factors such as dietary intake, cholesterol biosynthesis, and biliary secretion playing key roles (15). Gallstone disease (GD) can lead to acute cholecystitis or gallbladder inflammation, often resulting in severe abdominal pain and jaundice (16). Although GD is not fatal disease, it can cause significant gastrointestinal complications, including acute GD, pancreatitis, and gallbladder cancer (17; 18). Cholesterol super saturation is the primary risk factor for cholelithiasis, alongside nucleation and gallbladder hypo motility. Hypo motility is considered a critical factor in cholesterol gallstone disease (19). Additionally, conditions like cholecystitis, infections, narrowed biliary enteric anastomosis, post-traumatic biliary strictures and cholangitis are associated with the initial formation of stones in the biliary duct system (20). Among the molecular factors involved in gallstone formation, osteopontin (OPN) has gained attention for its multifaceted role in various pathological processes. OPN is implicated in the progression of atherosclerosis, cancer, metastasis, and hepatic inflammation or injury (21, 22). Recent experimental studies have demonstrated that OPN can modulate hepatic cholesterol metabolism, thereby contributing to the development of cholelithiasis (23). These findings suggest that OPN may serve as a key molecular link between inflammation, altered lipid homeostasis, and gallstone formation, further highlighting the complex interplay of metabolic and inflammatory pathways in the pathogenesis of gallstone disease. Vitamins are organic compounds containing carbon and hydrogen, essential for metabolic processes (24). Vitamins are organic compounds essential for numerous metabolic functions and play a critical role in maintaining cellular health by combating oxidative stress (24). Fat-soluble vitamins such as A, D3, and E act as potent antioxidants, yet the body cannot synthesize them, necessitating external supplementation to meet physiological needs (24). Vitamin A, available as retinoids from animal sources and provitamin A carotenoids from plants, supports immune function and epithelial integrity (4). Vitamin D, primarily acquired through sunlight and diet, exhibits antioxidant

properties comparable to or exceeding those of Vitamin E (25, 26). Notably, Vitamins E, C, and  $\beta$ -carotene are among the most effective antioxidants for protecting tissues against oxidative damage (4, 27), highlighting their potential importance in mitigating oxidative stress-related disorders such as gallstone disease. The research aimed to induce gallstone formation in rabbits previously subjected to high oxidative stress, followed by lithogenic treatment with dihydrocholesterol and cholic acid. Additionally, it sought to examine the impact of oxidative stress and gallstone formation on the gallbladder mucosa in these animals.

#### **Materials and Methods:**

##### **Ethical Approval**

This study involved the use of thirty-six apparently healthy rabbits of both sexes. All experimental protocols were reviewed and approved by the Local Ethics Committee of the College of Veterinary Medicine, University of Duhok (Approval No. CVM20190910UD).

##### **Animals**

This study was conducted at the College of Veterinary Medicine, University of Duhok, in the Kurdistan Region of Iraq. Thirty-six healthy local rabbits, aged 10-14 months, with weights ranging from 900 to 1480 grams, were utilized. Prior to the experiment, all rabbits were acclimatized in the animal holding facility and maintained under standard laboratory conditions for a minimum of one week. They were housed in cages and provided with a standard locally prepared diet and unrestricted access to tap water.

##### **Experimental Design**

Thirty six rabbits were used and divided them into six groups (6 rabbits per group), each group consisting of three males and three females, and rabbit was housed in a stainless cage, and they distributed in the following groups:

**Control Group:** Rabbits in this group did not receive any medications; they were fed a standard rabbit diet and provided with water for six weeks.  
**H<sub>2</sub>O<sub>2</sub> Administered Group:** Rabbits in this group were fed a standard rabbit diet and subjected to oxidative stress by adding 1% H<sub>2</sub>O<sub>2</sub> to their drinking water for six weeks.

**dihydrocholesterol + H<sub>2</sub>O<sub>2</sub> Group:** In addition to receiving 1% H<sub>2</sub>O<sub>2</sub> in their drinking water, rabbits in this group were fed a lithogenic diet containing 1% dihydro cholesterol starting from the fourth week and continuing until the end of the sixth week to induce gallstone disease.  
**dihydrocholesterol+ Vitamin AD3E Group:** Beginning in the fourth week of the trial and continuing until the conclusion, the rabbits in this group were fed 1% dihydrocholesterol. Additionally, they received twice weekly (every Sunday and Thursday) intramuscular injections of vitamin AD3E at a dose of 0.1 ml/ body weight as an antioxidant to help reduce oxidative stress

and prevent the production of gallstones. Cholic acid +H<sub>2</sub>O<sub>2</sub> group: The rabbits were given a lithogenic diet containing 0.5% cholic acid starting in the fourth week and continuing until the end of the sixth week to induce gallstones, in addition to 1% H<sub>2</sub>O<sub>2</sub> in their drinking water. Cholic acid +vitamin AD<sub>3</sub>E group: Beginning in the fourth week of the experiment and continuing until the end, the rabbits were fed 0.5% cholic acid. In addition, twice a week, they received intramuscular injections of vitamin AD<sub>3</sub>E every Sunday and Thursday (0.1 ml/b.w.) as an antioxidant to help prevent gallstone development and balance the state of oxidative stress.

#### Sample Collection

After the six-week feeding period, all animals were allowed to fast for the entire night. All rabbits were then sacrificed, and each one underwent an immediate autopsy, a cholecystectomy, and a gallbladder wash with

#### Result:

According to the current study's findings, **gallstones formed in 50% of rabbits in the DHC + vitamin AD<sub>3</sub>E group and in 100% of rabbits in the DHC + H<sub>2</sub>O<sub>2</sub> group**. Thus, the histopathological findings for all five treated groups were interrelated, but the severity and type of lesions varied according to the degree of lithogenic stimulation and stone formation. As seen in **figure 1A**, the **H<sub>2</sub>O<sub>2</sub> group** displayed extensive destruction of the gallbladder epithelium with complete desquamation and a marked increase in connective tissue or fibrosis, indicating aggressive oxidative injury. In contrast, **figure 1B** illustrated the effects of a lithogenic diet combined with H<sub>2</sub>O<sub>2</sub> in the **DHC + H<sub>2</sub>O<sub>2</sub> group**, where complex papillary structures were evident due to prominent mucosal hyperplasia, along with a thickened epithelial layer suggestive of dysplasia. Additional findings included irregular gland-like structures, stromal thickening, and mild infiltration of inflammatory cells, all of which pointed to chronic inflammatory processes alongside proliferative changes. However, **Figure 2A**, representing the **DHC + vitamins AD<sub>3</sub>E group**, revealed relatively less damage to the epithelial layer. There were projections of the epithelial lining forming fold-like structures, presence of goblet cells, and infiltration of

normal saline. Following the removal of the bile, each gallbladder was opened and fixed in 10% neutralized buffered formalin. The tissues were then dehydrated in progressively higher concentrations of alcohol, and the samples were cleared by placing them in xylene. Subsequently, tissues were embedded in pure white paraffin wax, which had a melting point of between 54 and 56 °C, in order to prepare paraffin blocks. To prepare the sections, the paraffin blocks were cut using a rotary microtome (Leica, Germany) at a thickness of 4-5 µm (28; 29). Ultimately, hematoxylin and eosin (H&E) stains were used to stain the sections. A field microscope was used to examine the prepared slides, and a digital computerized camera cannon (Leica, Germany) was used to take images. The histological alterations were examined and analyzed (30).

inflammatory cells within the lumen of the villi. The observation of Rokitansky-Aschoff sinuses suggests early remodeling of the gallbladder wall. These changes indicate a partial protective effect of vitamin supplementation, consistent with the lower incidence of stone formation. On the other hand, **Figure 2B** (from the **cholic + H<sub>2</sub>O<sub>2</sub> group**) showed similar mucosal changes to figure 2A, including hyperplastic mucosal folds, but lacked significant inflammatory cell infiltration. Instead, the muscular layer demonstrated notable fibrosis and interstitial edema, with overall mild damage to the gallbladder wall, suggesting a milder pathological outcome than the DHC + H<sub>2</sub>O<sub>2</sub> group. The final group, represented in **figure 3A and 3B**, was the **cholic + vitamins AD<sub>3</sub>E group**, which showed more pronounced histopathological alterations despite vitamin treatment. Severe infiltration of inflammatory cells was evident, along with adenomyomatous hyperplasia, prominent mucosal folds, and a thickened muscular layer. Rokitansky-Aschoff sinuses were also present. These findings indicate significant chronic inflammation and epithelial proliferation consistent with **severe cholecystitis**, possibly linked to persistent lithogenic stress despite antioxidant supplementation.



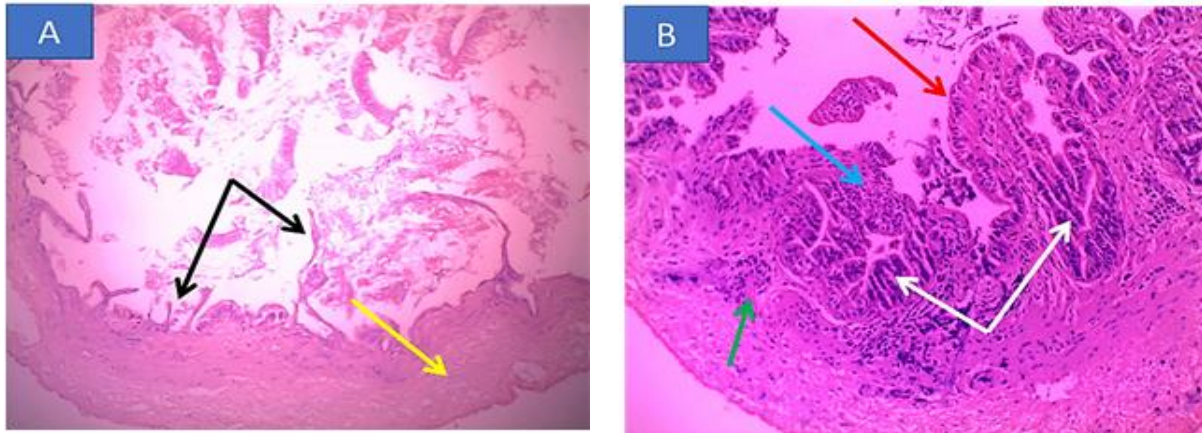

Fig;1. Histopathological examination of rabbit gallbladder exposed to H<sub>2</sub>O<sub>2</sub> shows severe damage and desquamation of epithelial layers of gallbladder (black arrow) fibrosis (yellow arrow) (A). (B) rabbits of DHC + H<sub>2</sub>O<sub>2</sub> group shows prominent mucosal hyperplasia with complex papillary structures (red arrow) and increased epithelial layers suggesting dysplasia (blue arrow). Irregular gland-like spaces, are present (white arrow). The thickened stroma and mild inflammatory infiltrate indicate chronic inflammation (green arrow). H&E 10x



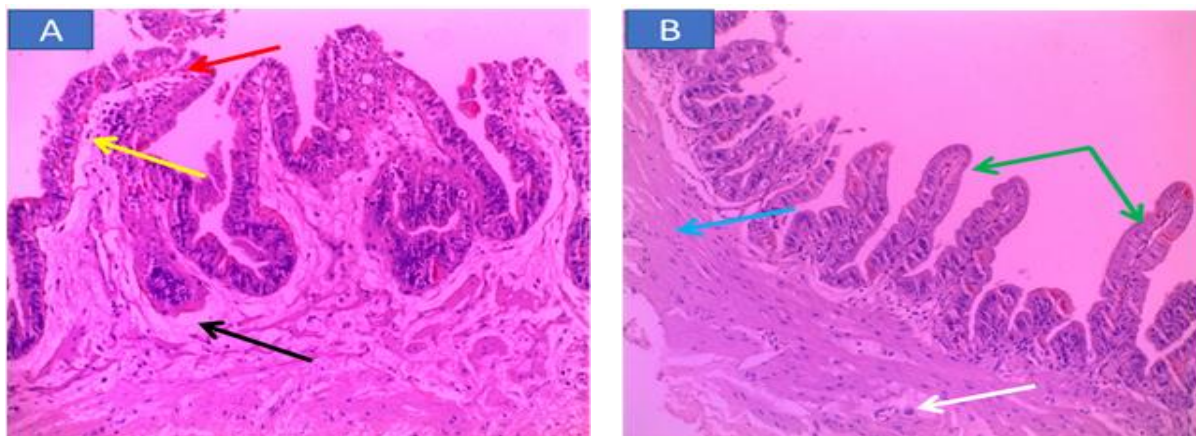

Fig;2. Histopathological examination of gallbladder of rabbits of DHC + vitamins AD3E group shows mild destruction of epithelial layer with projection of epithelial layers like folds (red arrow) and presence of goblet cells as well as infiltration of inflammatory cells in the lumen of villi (yellow arrow) and Rokitansky-Aschoff sinuses (black arrow)(A).The (B) section was the cholic + H<sub>2</sub>O<sub>2</sub> group, the gallbladder mucosa shows hyper plastic mucosal folds (green arrow) without significant inflammation but there is fibrosis in the muscular layer (blue arrow) and some edema (white arrow) . H,E 10 X



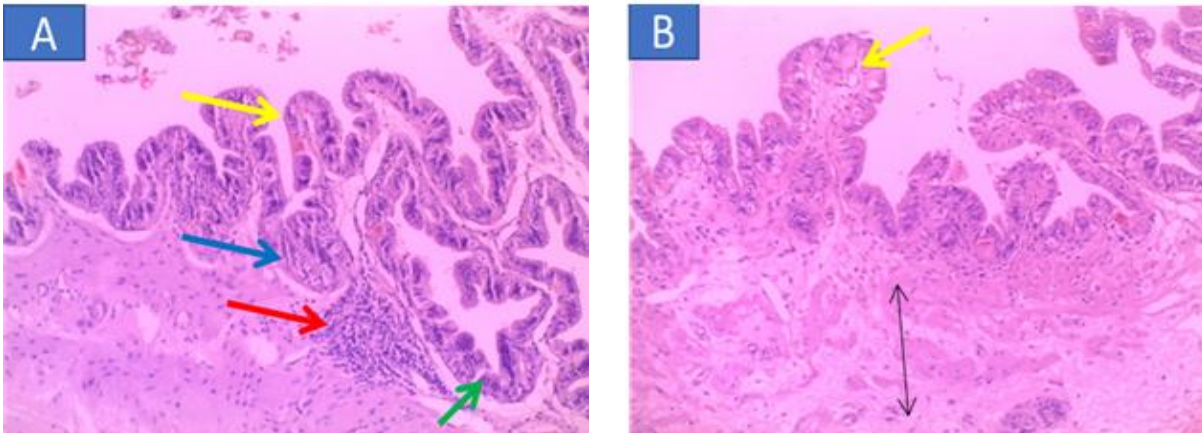

Fig;3. Histopathological examination of gallbladder of cholic + vit.AD3E group shows severe infiltration of inflammatory cells (red arrow) , adenomyomatous hyperplasia (blue arrow) with prominent mucosal folds (yellow arrow), thickened muscular layer (black arrow), and Rokitansky-Aschoff sinuses (green arrow) (A&B). H,E 10X.

### Discussion

This study showed that there was a variation in the results between the experimental groups, particularly with respect to gallstone formation, tissue damage, and the protective role of vitamin AD3E. The group exposed to 1% hydrogen peroxide (H<sub>2</sub>O<sub>2</sub>) alone exhibited severe damage to the gallbladder, with complete desquamation of the epithelial layers. This finding aligns with (31) that have demonstrated the deleterious effects of oxidative stress on the biliary system. Oxidative stress, characterized by an overproduction of reactive oxygen species (ROS), leads to lipid peroxidation, protein damage, and apoptosis of gallbladder epithelial cells. In the H<sub>2</sub>O<sub>2</sub> group, the ROS likely overwhelmed the cellular antioxidant defenses, resulting in significant tissue damage. The destruction of the epithelial layer is crucial as it disrupts the gallbladder's primary function of bile storage and concentration, which could further exacerbate gallstone formation. The lack of protective goblet cells in the H<sub>2</sub>O<sub>2</sub> group, as observed histologically, could indicate that oxidative stress impairs the mucosal defenses of the gallbladder, contributing to the extensive damage observed (32). However; the combination of oxidative stress and a lithogenic diet (DHC + H<sub>2</sub>O<sub>2</sub> group) resulted in 100% gallstone formation, indicating a strong synergistic effect between these factors. This finding supports earlier research that demonstrates the role of oxidative stress in exacerbating cholesterol crystallization and gallstone formation. The addition of H<sub>2</sub>O<sub>2</sub> likely accelerated the oxidative modification of cholesterol and bile acids, leading to an environment conducive to gallstone nucleation and growth (32). Furthermore; (33) showed that oxidative stress has been shown to impair gallbladder motility, contributing to bile stasis, which is a key factor in the pathogenesis of gallstones. The histological evidence of

epithelial damage and desquamation in this group suggests that the combined effect of oxidative stress and a lithogenic diet created a profoundly pathological environment within the gallbladder, making it highly susceptible to gallstone formation (33). In contrast, the group treated with vitamin AD3E (DHC + Vitamins AD3E) showed a significant reduction in gallstone formation (50%), as well as milder histopathological changes, such as only mild inflammatory cell infiltration and some preservation of the epithelial structure. These results emphasize the protective role of antioxidants in mitigating the effects of oxidative stress (34). Vitamin AD3E (a combination of vitamins A, D<sub>3</sub>, and E) is known for its strong antioxidant properties. Specifically, vitamin E is a lipid-soluble antioxidant that protects cell membranes from oxidative damage by neutralizing free radicals. Vitamin A has also been shown to enhance mucosal immunity, while vitamin D plays a role in modulating inflammation. In this study, the presence of goblet cells and mild damage in the DHC + Vitamins AD3E group suggests that the antioxidant properties of these vitamins helped preserve the epithelial integrity and mucosal defenses of the gallbladder (35). This result aligns with earlier findings (36) that demonstrated the protective effects of antioxidants in models of gallstone formation. However, it is important to note that while vitamin AD3E reduced the incidence of gallstones by half, it did not completely prevent their formation, indicating that oxidative stress and lithogenic diets still played a significant role in this process. The presence of mild inflammation and epithelial hyperplasia further supports this conclusion. On the other hand; the groups fed a cholic acid-rich diet also exhibited significant histopathological changes. Cholic acid, a bile acid, is known to increase cholesterol saturation in bile, promoting the formation of cholesterol gallstones. The

Cholic + H<sub>2</sub>O<sub>2</sub> group displayed marked edema in the muscular layer and elongated folds in the epithelial lining, both indicative of cholecystitis and bile stasis. These findings suggest that cholic acid exacerbates the effects of oxidative stress on the gallbladder, as seen in the structural changes and inflammation (37; 38). In the Cholic + Vitamins AD3E group, although antioxidants reduced some of the tissue damage, severe cholecystitis, hyperplasia, and mild ulceration were still observed. This suggests that while vitamin AD3E provided some protection, the aggressive lithogenic environment created by the cholic acid diet and oxidative stress was not completely mitigated (39). Previous studies have also noted that while antioxidants can reduce oxidative damage, they may not entirely prevent gallstone formation in the presence of strong lithogenic stimuli.

#### Pathophysiology of Gallstone Formation and Cholecystitis

The development of gallstones and cholecystitis observed in this study can be attributed to a combination of oxidative stress, cholesterol super saturation, and bile stasis. These factors disrupt the delicate balance of bile components, leading to crystallization and stone formation. Inflammation, as observed in multiple groups, is both a consequence of gallstone formation and a contributing factor, as it promotes further gallbladder dysfunction (38). While the presence of goblet cells and fold projections in some groups suggests a compensatory mechanism by the gallbladder in response to chronic irritation, possibly attempting to enhance mucus production and protect against bile acid-induced injury. However, in groups with severe oxidative stress, such as the H<sub>2</sub>O<sub>2</sub> group, these protective mechanisms were overwhelmed (40).

#### References:

1. Thamer, S. J. (2022). Pathogenesis, diagnosis and treatment of gallstone disease: a brief review. *Biomedicine and Chemical Sciences*, 1(2), 70-77. doi:<https://doi.org/10.48112/bcs.v1i2.99>
2. Chen, G., and Wu, S. (2020). Role of baicalin and liver X receptor alpha in the formation of cholesterol gallstones in mice. *Gastroenterology Research and Practice*, 2020(1), 1343969. <https://doi.org/10.1155/2020/1343969>
3. Lin, J., Lu, M., Shao, W. Q., Chen, Z. Y., Zhu, W. W., Lu, L., and Chen, J. H. (2016). Osteopontin deficiency alters biliary homeostasis and protects against gallstone formation. *Scientific Reports*, 6(1), 30215. <https://doi.org/10.1038/srep30215>
4. Sinbad, O. O., Folorunsho, A. A., Olabisi, O. L., Ayoola, O. A., and Temitope, E. J. (2019). Vitamins as antioxidants. *Journal of Food Science and Nutrition Research*, 2(3), 214-235. doi:10.26502/jfsnr.2642-11000021
5. Adwas, A. A., Elsayed, A., Azab, A. E., and Quwaydir, F. A. (2019). Oxidative stress and antioxidant mechanisms in human body. *J. Appl. Biotechnol. Bioeng*, 6(1), 43-47. <https://doi.org/10.15406/jabb.2019.06.00173>
6. Jeong, J. H., Yi, J., Hwang, M. K., Hong, S. J., Sohn, W. M., Kim, T. S., and Pak, J. H. (2021). The overactivation of NADPH oxidase during *Clonorchis sinensis* infection and the exposure to N-nitroso compounds promote periductal fibrosis. *Antioxidants*, 10(6), 869. doi:10.3390/antiox10060869
7. Lennicke, C., Rahn, J., Lichtenfels, R., Wessjohann, LA, and Seliger, B (2015) Hydrogen peroxide – production, fate, and role in redox signaling of tumor cells. *Cell Communication and Signaling*, 13(39), 1-

#### Funding

This research had no specific fund; however, it was self-funded by the authors.

#### Acknowledgment

We sincerely appreciate everyone who contributed to this study, with particular gratitude to the staff at the research center of the College of Veterinary Medicine.

#### Conflict of interest

There is no conflict of interest in the present research as confirmed by the authors.

#### Conclusion and Implications

This study highlights the critical role of oxidative stress in the pathogenesis of gallstone formation and gallbladder damage. The findings confirm that a lithogenic diet combined with oxidative stress leads to severe gallbladder injury and promotes gallstone formation. However, antioxidant treatment with vitamin AD3E offers significant protection by reducing oxidative damage, inflammation, and the incidence of gallstones. While the antioxidant effect is not absolute, it presents a promising therapeutic approach for preventing gallstone formation and mitigating gallbladder injury in the presence of oxidative stress. Future research should explore the dose-dependent effects of antioxidants and investigate other potential agents that could provide more comprehensive protection against gallstone formation, especially in individuals with high oxidative stress or dietary risk factors. Additionally, a longer-term study could help assess whether continuous antioxidant treatment might prevent gallstone recurrence after initial formation.

9. <https://biosignaling.biomedcentral.com/articles/10.1186/s12964-015-0118-6>
8. Park, B.K., Chung, B.C.H. Lee, J. H. Suh, J.H., Park, S.W., Song, S.Y., et al. (2003). Role of oxygen free radicals in patients with acute pancreatitis. *World Journal of Gastroenterology*, 9(10), 2266-2269. doi: 10.3748/wjg.v9.i10.2266
9. Selim, N.A., Abdel-Khalek, A.M., Nada S.A., El-MedanySh.A (2008). Response of growing rabbits to dietary antioxidant vitamins E and C. 1. Effect on performance. *Nutrition and Digestive Physiology*, 10(13), 803-807. <http://world-rabbit-science.com/WRSA-Proceedings/Congress-2008-Verona/Papers/N-Selim.pdf>
10. Yadav, A., Kumari, R., Yadav, A., Mishra, J.P., Srivatsa, S., and Prabha, S. (2016). Antioxidants and its functions in the human body - A Review. *Research in Environment and Life Sciences*, 9 (11), 1328-1331. <https://www.researchgate.net/publication/311674771>
11. Ha, H.L, Shin, H.J, Feitelson, M.A, Yu, D.Y. (2010). Oxidative stress and antioxidants in hepatic pathogenesis. *World J Gastroenterol*, 16(48), 6035-6043. <https://doi.org/10.3748/wjg.v16.i48.6035>
12. Matough, F.A, Budin, S.B, Hamid, Z.A., Alwahaibi, N., Mohamed,J.(2012). The role of oxidative stress and antioxidants in diabetic complications. *Sultan Qaboos University Medical Journal*, 12 (1), 556–569. doi: 10.12816/0003082
13. Chen, Y., Kong, J. and Wu, S. (2015). Cholesterol gallstone disease: focusing on the role of the gallbladder. *Laboratory Investigation* 95: 124-131. <https://www.nature.com/articles/labinvest2014140#citeas>
14. Tharp, K.M., Khalifeh-Soltani, A., Park, H.M., Yurek, D.A., Falcon, A., Wong, L., et al. (2016). Prevention of gallbladder hypomotility via FATP2 inhibition protects from lithogenic diet-induced cholelithiasis. *American Journal of Physiology - Gastrointestinal and Liver Physiology*, 310(10), 855–864. doi: 10.1152/ajpgi.00316.2015
15. Lee, E. J., Kim, M.H., Kim, Y.R., Park, J.W., and Park, W.J. (2018). Proteasome inhibition protects against diet-induced gallstone formation through modulation of cholesterol and bile acid homeostasis. *International Journal of Molecular Medicine*, 41(3), 1715–1723. doi: 10.3892/ijmm.2017.3326
16. Cona, M.M., Liu, Y., Yin, T., Feng, Y., Chen, F., Mulier, S., et al. (2016). Rat model of cholelithiasis with human gallstones implanted in cholestasis-induced virtual gallbladder. *World J Methodol*, 6(2), 154-162. doi: 10.5662/wjm.v6.i2.154
17. Sun, H., Tang, H., Jiang, S., Zeng, L., Chen, E., Zhou, T., and Wang, y. (2009). Gender and metabolic differences of gallstone diseases. *World J Gastroenterol*, 15(15), 1886-1891. <https://doi.org/10.3748/wjg.15.1886>
18. Shubha, M.C., Reddy, R.R.L., Srinivasan,K.(2011). Antilithogenic influence of dietary capsaicin and curcumin during experimental induction of cholesterol gallstone in mice. *Applied Physiology Nutrition and Metabolism*, 36(2), 201–209. <https://doi.org/10.1139/h10-102>
19. Günay, Y., Tütüncü, T., Öcalan, T., Bilgihan, A., Korkmaz, G., and Kama, N. A.(2019). Assessment of effects of thyrotoxicosis on gallstone formation in rabbits. *Med Bull Haseki*, 57, 91-97. doi: 10.4274/haseki.galenos.2019.4752
20. Srivastava, A. (2020). Evaluation of the biochemical changes in bile under the influence of the compound indigenous drug in biliary stone diseases. *Gastroenterol Hepatol Open Access*, 11(5), 164-170. doi: 10.15406/ghoa.2020.11.00434
21. Si, J., Wang, Ch., Zhang, D., Wang, B., Hou, W., Zhou, Y. (2020). Osteopontin in bone metabolism and bone diseases. *Med Sci Monit*, 30 (26), e919159. <http://dx.doi.org/10.12659/MSM.919159>
22. Moorman, H.R., Poschel, D., Klement, J.D, Lu, Ch., Redd, P.S, Liu, K. (2020). Osteopontin: a key regulator of tumor progression and immunomodulation. *Cancers*, 12(3379), 1-31. doi: 10.3390/cancers12113379
23. Lin, J., Shao, W., Chen, Q., Zhu, W., Lu, I., Jia, H., Chen, J. (2017). Osteopontin deficiency protects mice from cholesterol gallstone formation by reducing expression of intestinal NPC1L1. *Molecular medicine reports*, 16(2). 1785-1792. doi: 10.3892/mmr.2017.6774
24. Sharaf, A.K., El-Darawany, A.A., Nasr, A.S., and Habeeb, A.A.M. (2019). Recent techniques for amelioration the effect of heat stress conditions on male rabbits. *Zagazig J. Agric. Res*, 46(2), 501-514. <https://doi.org/10.21608/zjar.2019.33404>
25. Mokhtari1, Z., Hekmatdoost, A., and Nourian, M. (2017). Antioxidant efficacy of vitamin D. *Journal of Parathyroid Disease*, 5(1), 11–16. <http://www.jparathyroid.com/>
26. Abbas, R.S., Abdulridha, M.K. and Shafek, M.A. (2017). Study the potential antioxidant effect of vitamin D3 supplementation on the level of extracellular superoxide dismutase in asthmatic patients. *Asian J Pharm Clin Res*, 10(7), 258-262. doi:http://dx.doi.org/10.22159/ajpcr.2017.v10i7.18816
27. Axita, P.V., Parth, R.M., Prachi, K.P., Payal, K.G., Zalak, R.R and Meenu, S.S (2022). Analysis of antioxidants and its properties of vitamins as a key source for human health. *Acta Scientifica Nutritional*

- Health*, 6(3), 104-114. doi: 10.31080/ASNH.2022.06.1015
28. Huwait, A.J.R., Hamza, B.S., Mohammed, Y.J. and Ali, Q. (2025). Clinical and histopathological study of inclusion body hepatitis in broilers in Basrah governorate. *Al-Qadisiyah J. Vet. Med. Sci.*, 24 (1), 116-121 DOI:10.29079/qjvms.2025.156335.1057
29. Hassan, D.M. and Jarad, N.I. (2025). Microscopic and histological study of *Sarcocystis* species infection in slaughter camel in Al-Diwaniyah Province, Iraq. *Al-Qadisiyah J. Vet. Med. Sci.*, 24 (1): 63-67. doi.org/10.29079/qjvms.2025.153873.1042
30. Luna, L.G. (1968). *Manual of Histologic Staining Method of the Armed Forces Institute of Pathology*, by McGraw Hill Co. United States of America, ed 3rd. 1-46
31. Halliwell, B. A. R. R. Y., Gutteridge, J. M., and Cross, C. E. (1992). Free radicals, antioxidants, and human disease: where are we now? PMID: 1593209.
32. Subbiah, M. T. R. (2001). Mechanisms of cholesterol gallstone formation. *Annual Review of Nutrition*, 21, 83-108. PMID: 11375432
33. Misciagna, G., Centonze, S., Leoci, C., Guerra, V., Cisternino, A. M., Ceo, R., and Trevisan, M. (1999). Diet, physical activity, and gallstones—a population-based, case-control study in southern Italy. *The American journal of clinical nutrition*, 69(1), 120-126. doi: 10.1093/ajcn/69.1.120. PMID: 9925133.
34. Traber, M. G., and Atkinson, J. (2007). Vitamin E, antioxidant and nothing more. *Free Radical Biology and Medicine*, 43(1), 4-15. <https://pmc.ncbi.nlm.nih.gov/articles/PMC2040110/pdf/nihms25833.pdf>
35. Pappa, H. M., Bern, E., Kamin, D., and Grand, R. J. (2008). Vitamin D status in gastrointestinal and liver disease. *Current opinion in gastroenterology*, 24(2), 176-183. PMID: 18301268, doi:10.1097/MOG.0b013e3282f4d2f3.
36. Burton, G. W., and Ingold, K. U. (1986). Vitamin E: application of the principles of physical organic chemistry to the antioxidant behavior of vitamin E in vivo. *Accounts of Chemical Research*, 19(7), 194-201.
37. Lambou-Gianoukos, S., and Heller, S. J. (2008). Lithogenesis and bile metabolism. *Surgical Clinics of North America*, 88(6), 1175-1194. <https://doi.org/10.1016/j.suc.2008.07.009>
38. Gesquière, L., Loreau, N., Minnich, A., Davignon, J., and Blache, D. (1999). Oxidative stress leads to cholesterol accumulation in vascular smooth muscle cells. *Free Radical Biology and Medicine*, 27(1-2), 134-145. PMID: 10443930 DOI: 10.1016/s0891-5849(99)00055-6
39. Sies, H. (1997). Oxidative stress: oxidants and antioxidants. *Experimental Physiology*, 82(2), 291-295. DOI: 10.1113/expphysiol.1997.sp004024.
40. Van Erpecum, K. J. (2011). Pathogenesis of cholesterol and pigment gallstones: an update. *Clinics and research in hepatology and gastroenterology*, 35(4), 281-287. PMID: 21353662 DOI: 10.1016/j.clinre.2011.01.009